### Premenopausal asymptomatic complex cyst (19/01/2026)



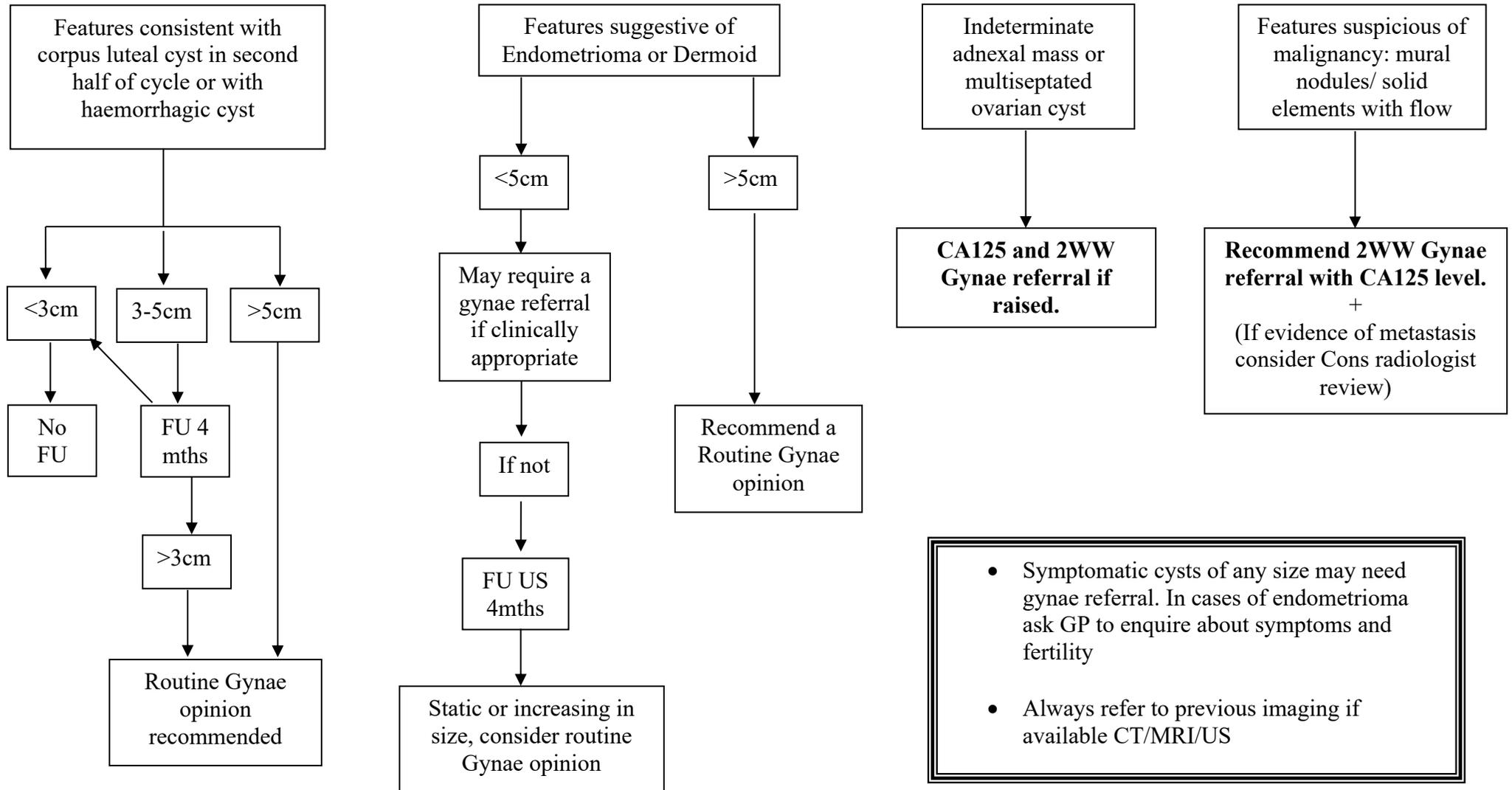

- Symptomatic cysts of any size may need gynae referral. In cases of endometrioma ask GP to enquire about symptoms and fertility
- Always refer to previous imaging if available CT/MRI/US